



Alexis LACOUT, Pierre Yves MARCY

Homme de 60 ans

Cathéter pulmonaire



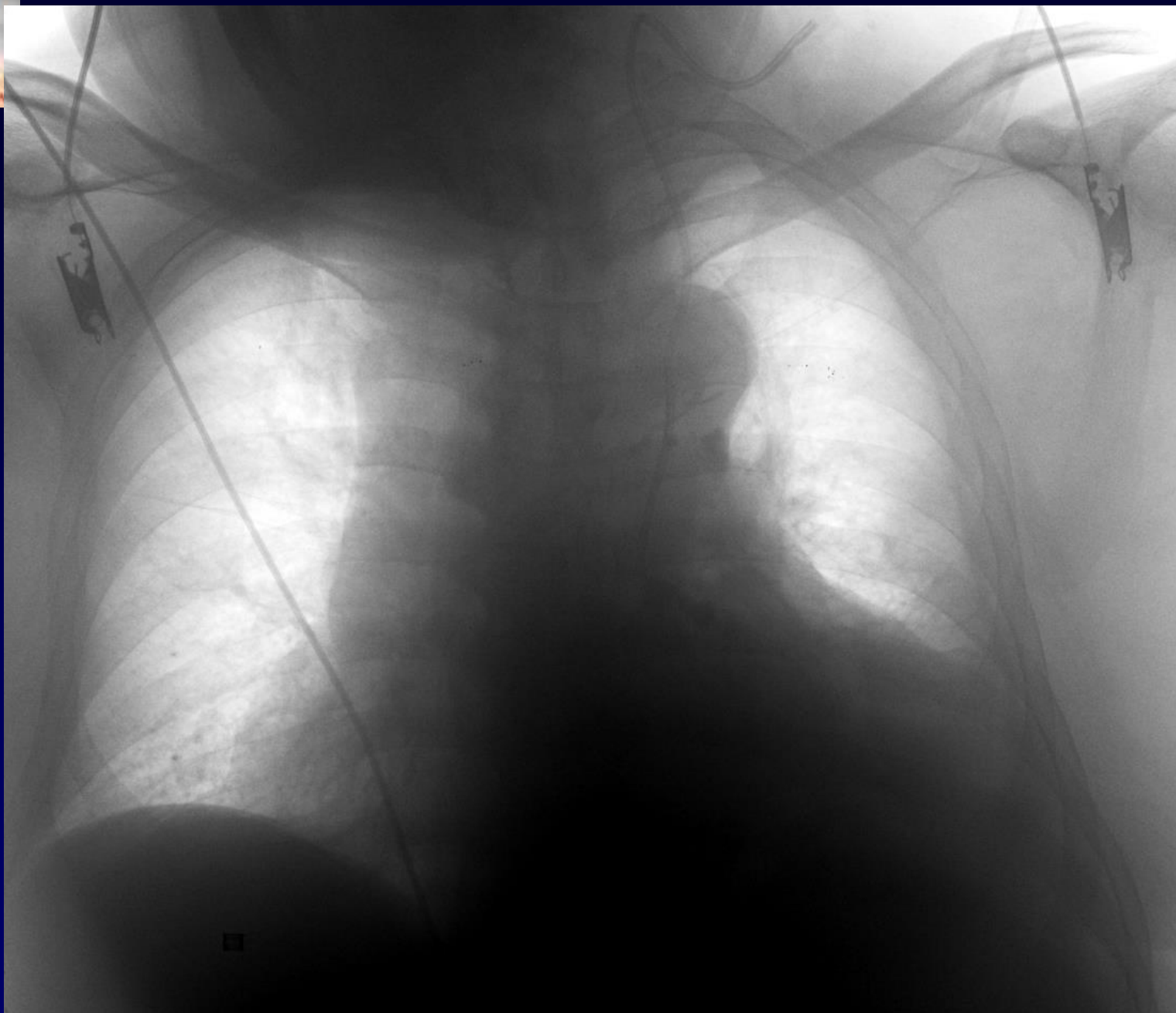

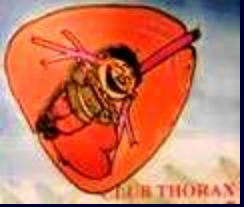

VCS gauche ?



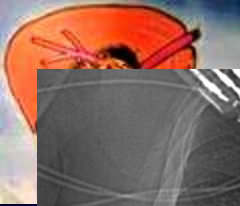

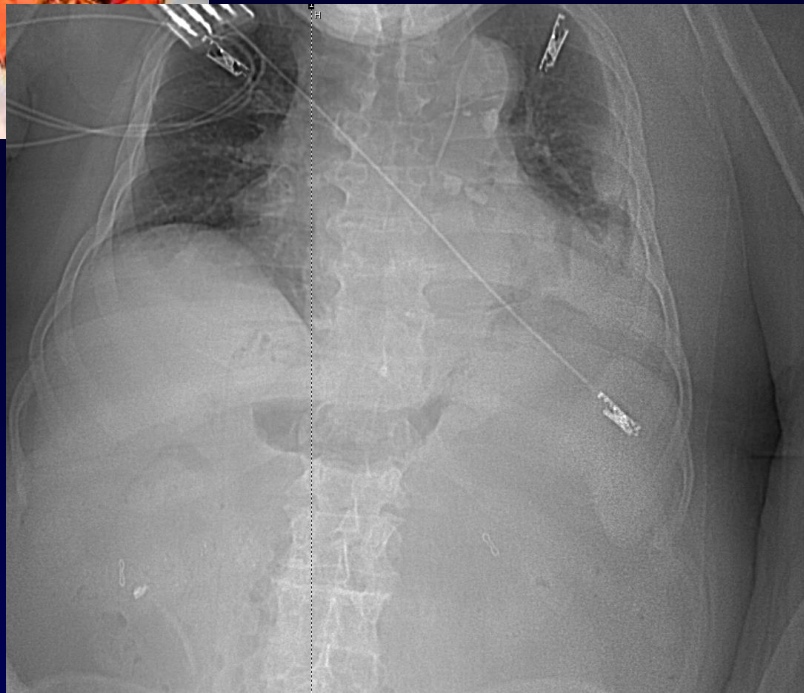

Importance du
scout view...









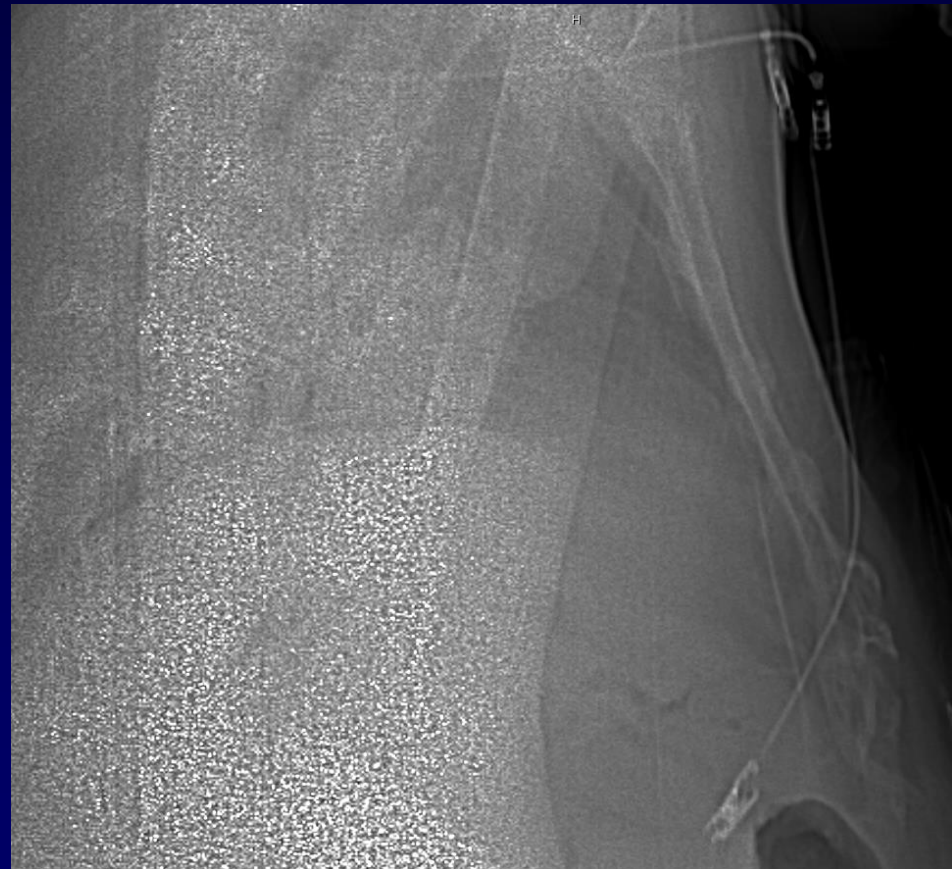

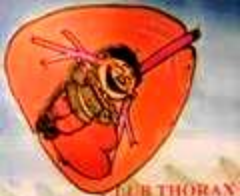

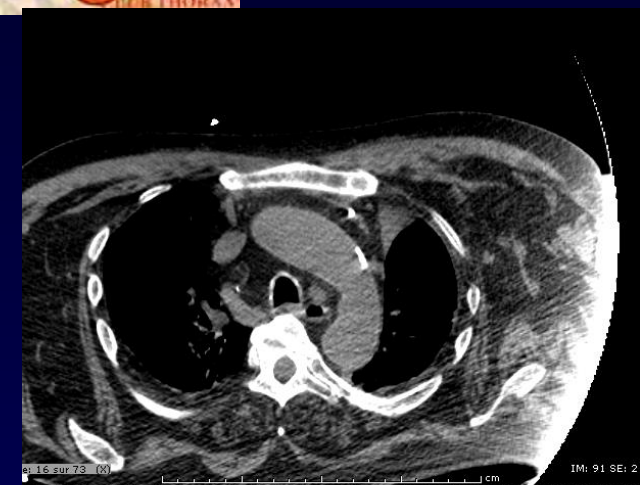

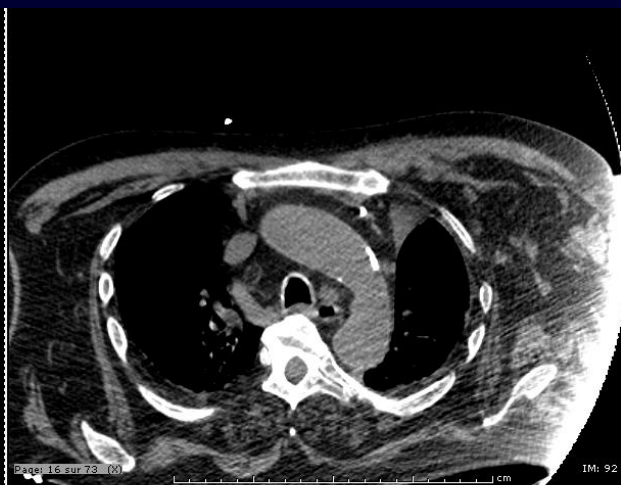

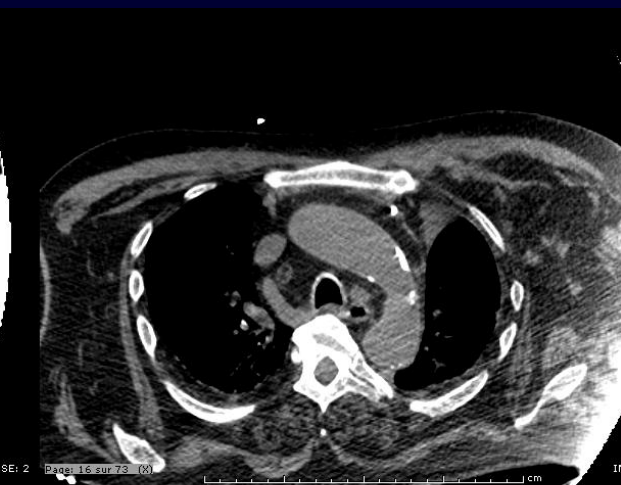

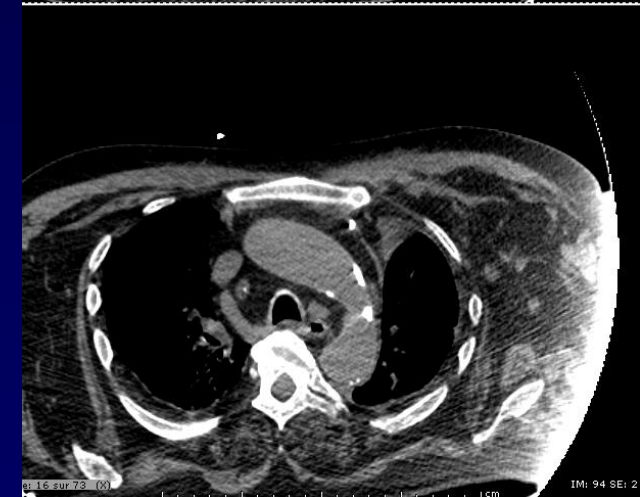

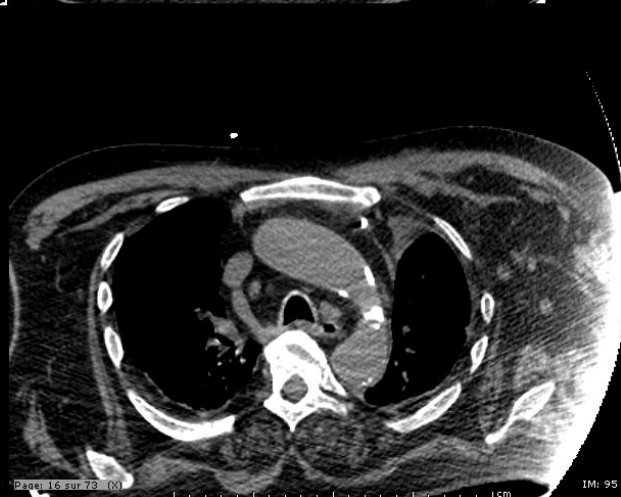

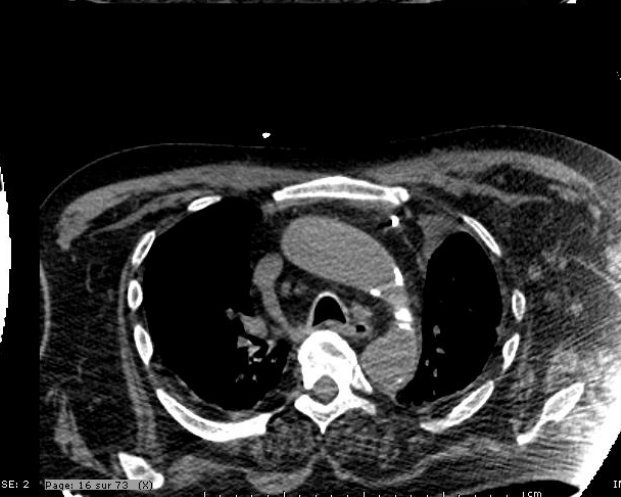

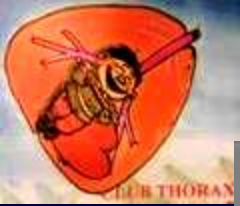

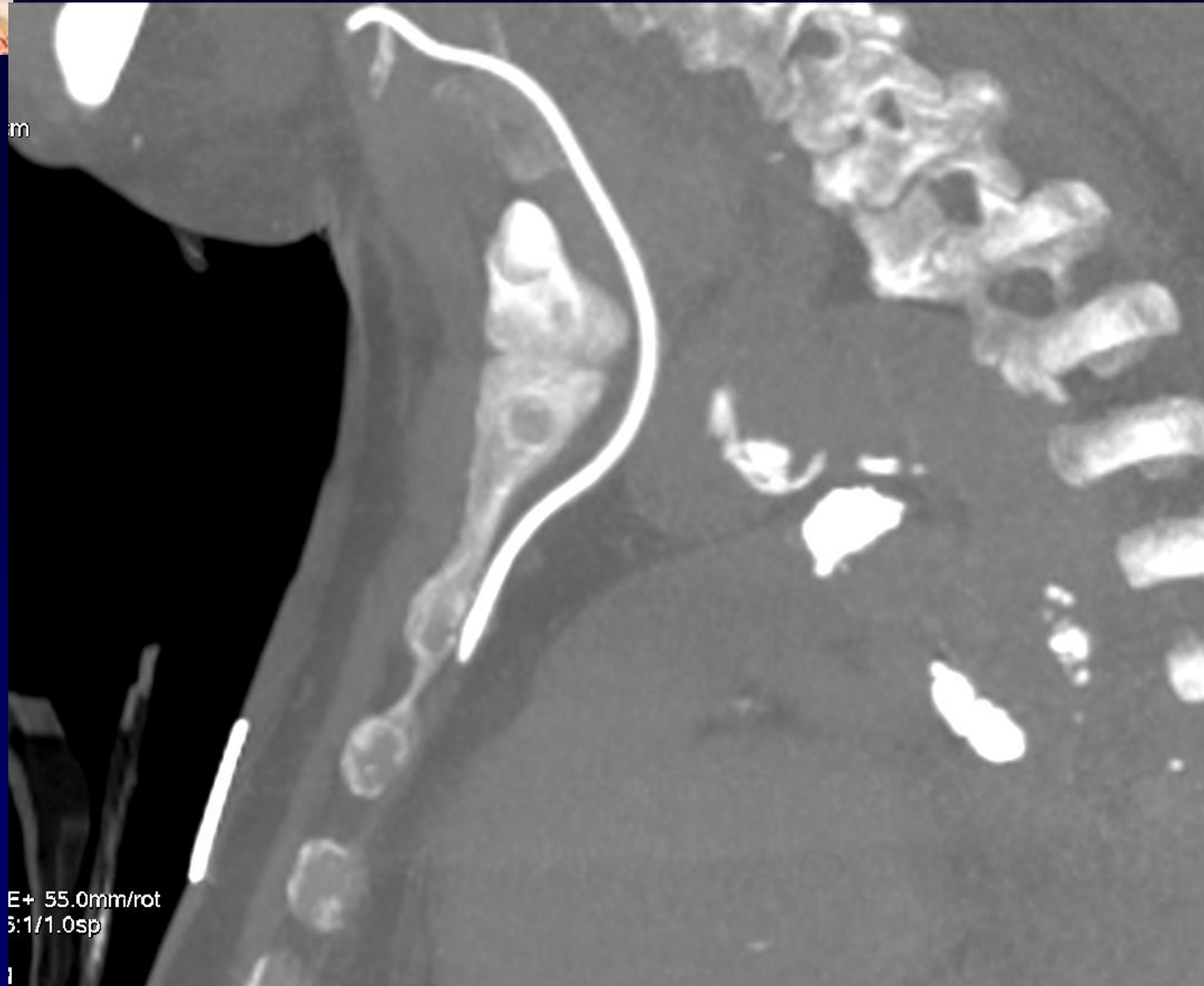

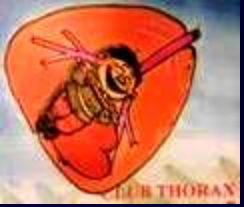

Diagnostic ?



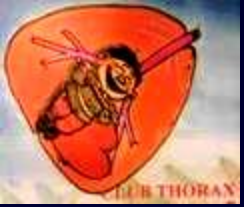

KT dans la veine thoracique interne gauche

Cause ?



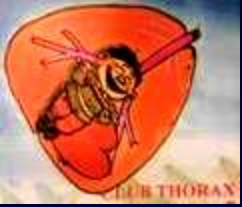

Tronc veineux innominé gauche atrophique (ATCD de KT)



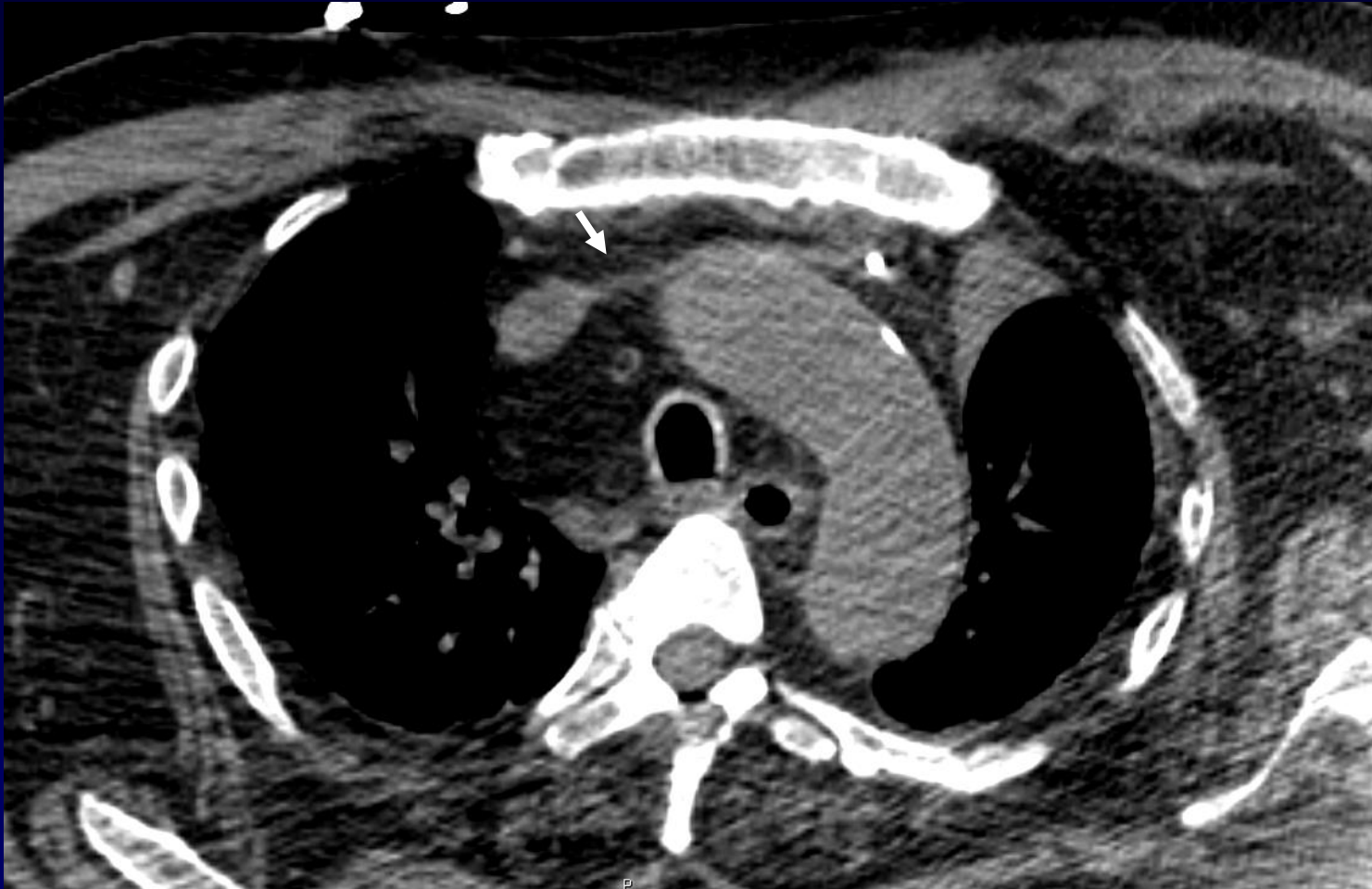

Lacout A, El Hajjam M, Thariat J, Marcy PY. Dealing with vanishing central veins. J Vasc Access. 2012 Oct-Dec;13(4):534-5. doi: 10.5301/jva.5000059.

